anterior view



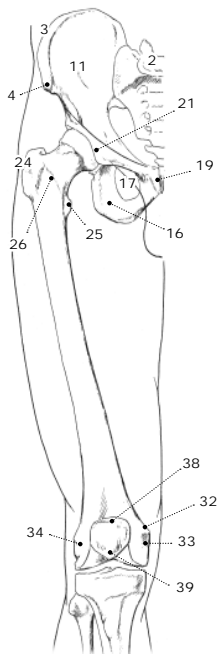

lateral view



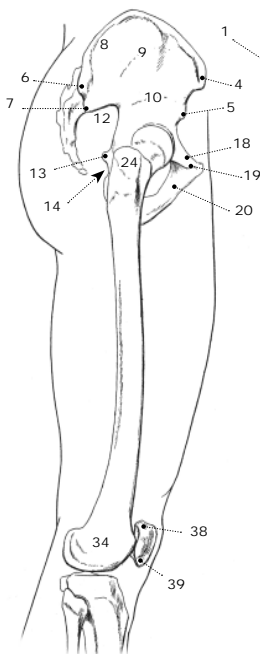

posterior view



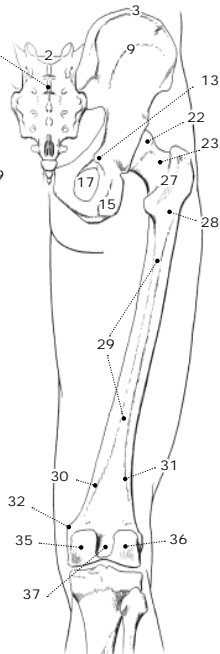

Sacrum

- 1. _____
- 2. _____

Os Coxae (ilium, ischium & pubis)

- 3. _____
- 4. _____
- 5. _____
- 6. _____
- 7. _____
- 8. _____
- 9. _____
- 10. _____
- 11. _____
- 12. _____

- 13. _____
- 14. _____
- 15. _____
- 16. _____
- 17. _____
- 18. _____
- 19. _____
- 20. _____
- 21. _____
- Femur**
- 22. _____
- 23. _____
- 24. _____
- 25. _____
- 26. _____

- 27. _____
- 28. _____
- 29. _____
- 30. _____
- 31. _____
- 32. _____
- 33. _____
- 34. _____
- 35. _____
- 36. _____
- 37. _____

Patella

- 38. _____
- 39. _____